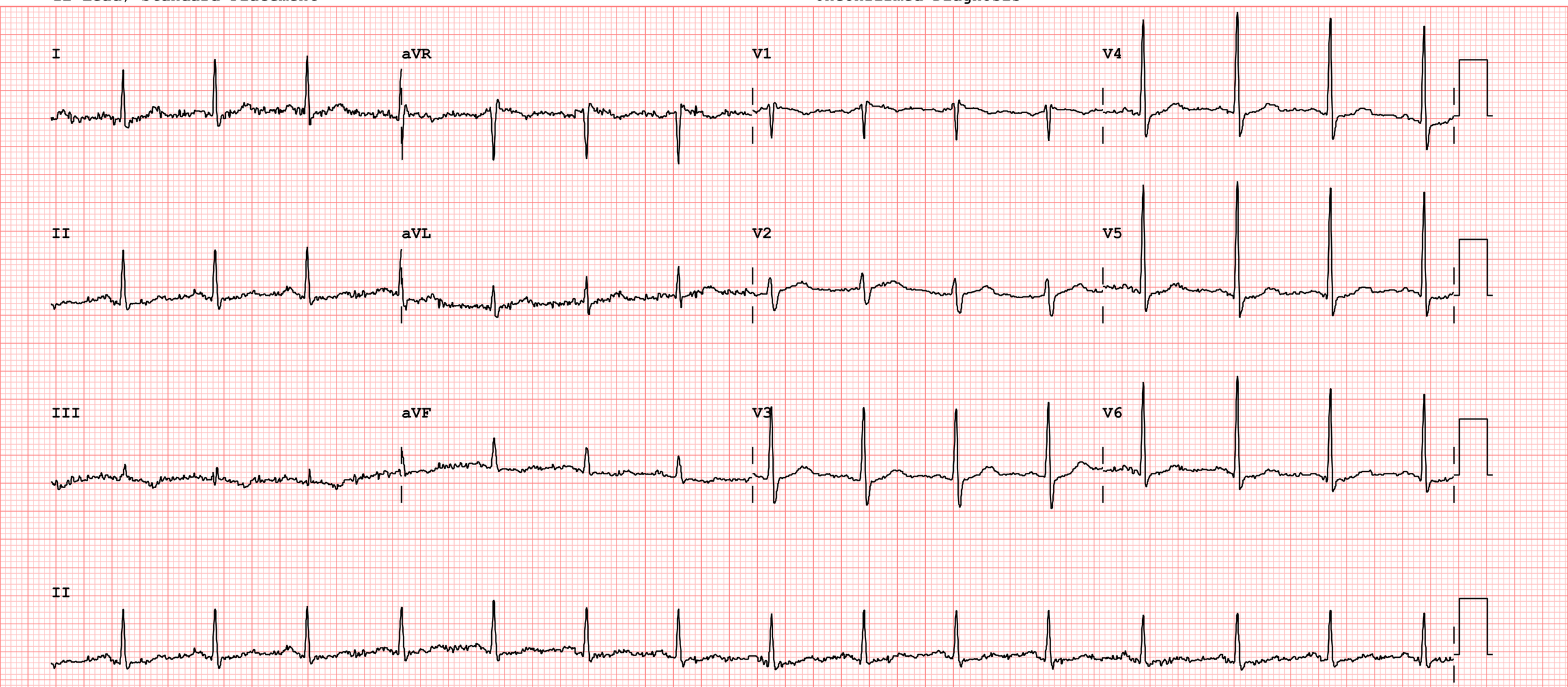
SHYAMKURA MOHANREDDY 22/01/2024 18:35:48

67 Years Male SRINIVASA HEART CENTRE,HNK,WGL.

Rate	90	. SINUS RHYTHM	normal P axis, V-rate 50- 99
RR	667	. RSR' IN V1 OR V2, RIGHT VCD OR RVH	QRS area positive & R' V1/V2
PR	138	. BORDERLINE T ABNORMALITIES, INFERIOR LEADS	T flat/neg, II III aVF
QRSD	98		
QT	357		
QTcB	437		
QTcF	409		
--AXIS--			
P	52		
QRS	45		
T	-25		

- BORDERLINE ECG -

12 Lead; Standard Placement Unconfirmed Diagnosis



Device: Speed: 25 mm/sec Limb: 10 mm/mV Chest: 10.0 mm/mV F 60~ 0.15-150 Hz 100B CL P?